Pericardium

Pericardium

Layers of pericardium



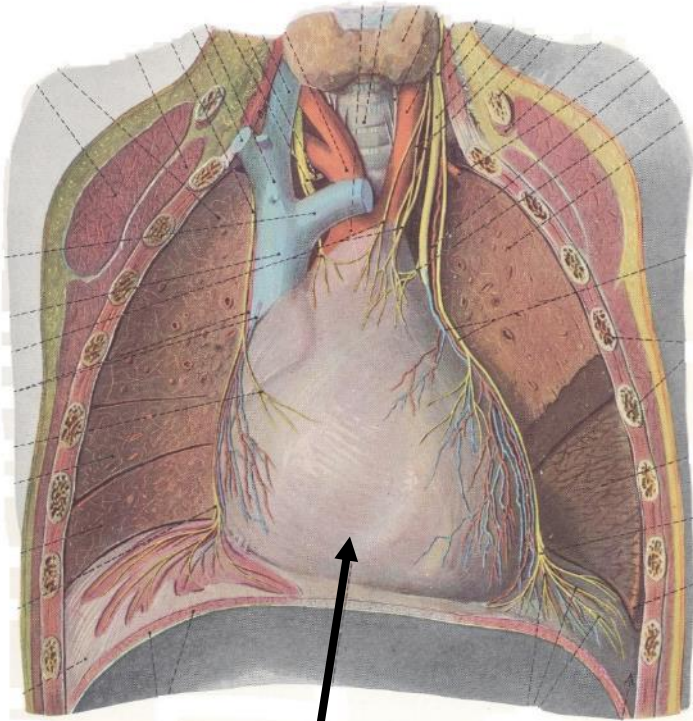

fibrous pericardium

parietal layer of serous pericardium



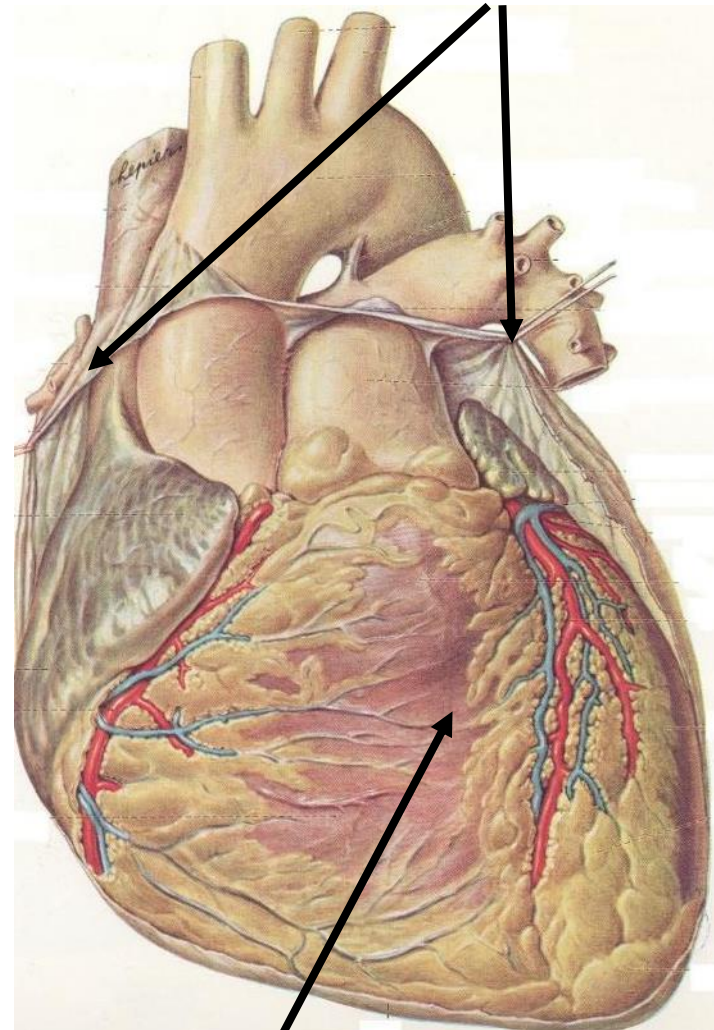

visceral layer of serous pericardium

Pericardium

Primitive heart tube in the pericardial sac



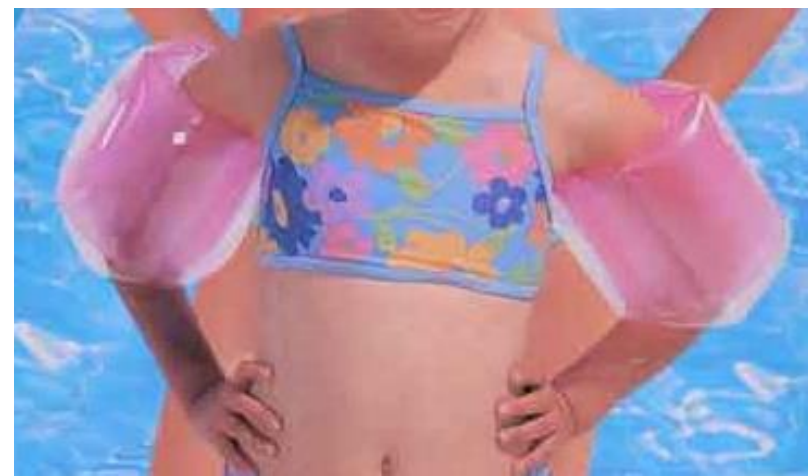

outflow tract

epicardium (visceral pericardium)

mesocardium

pericardial cavity

fibrous pericardium

parietal pericardium

outflow tract

transverse sinus of pericardium

inflow tract

inflow tract



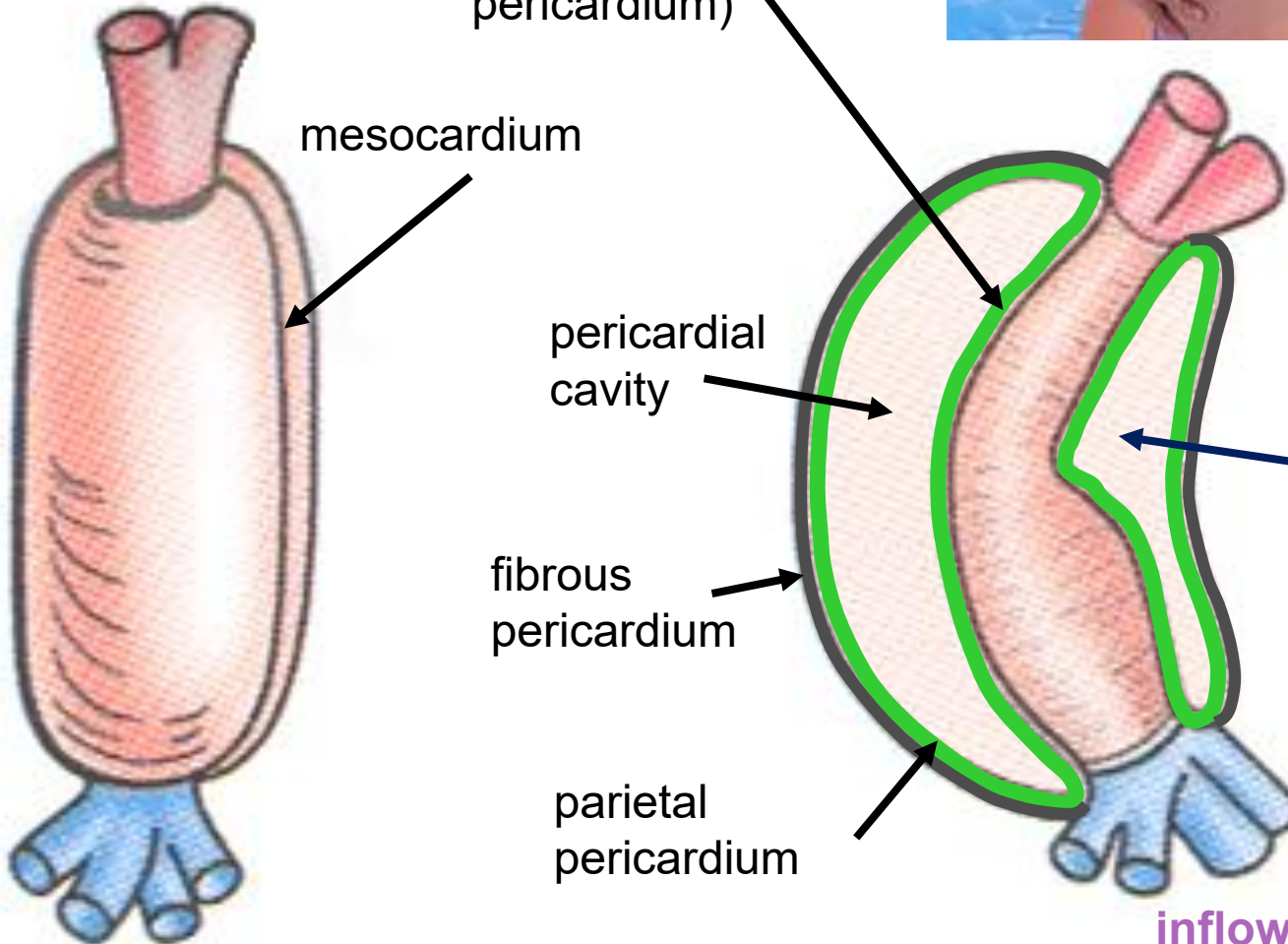

Pericardium

Primitive heart tube in the pericardial sac



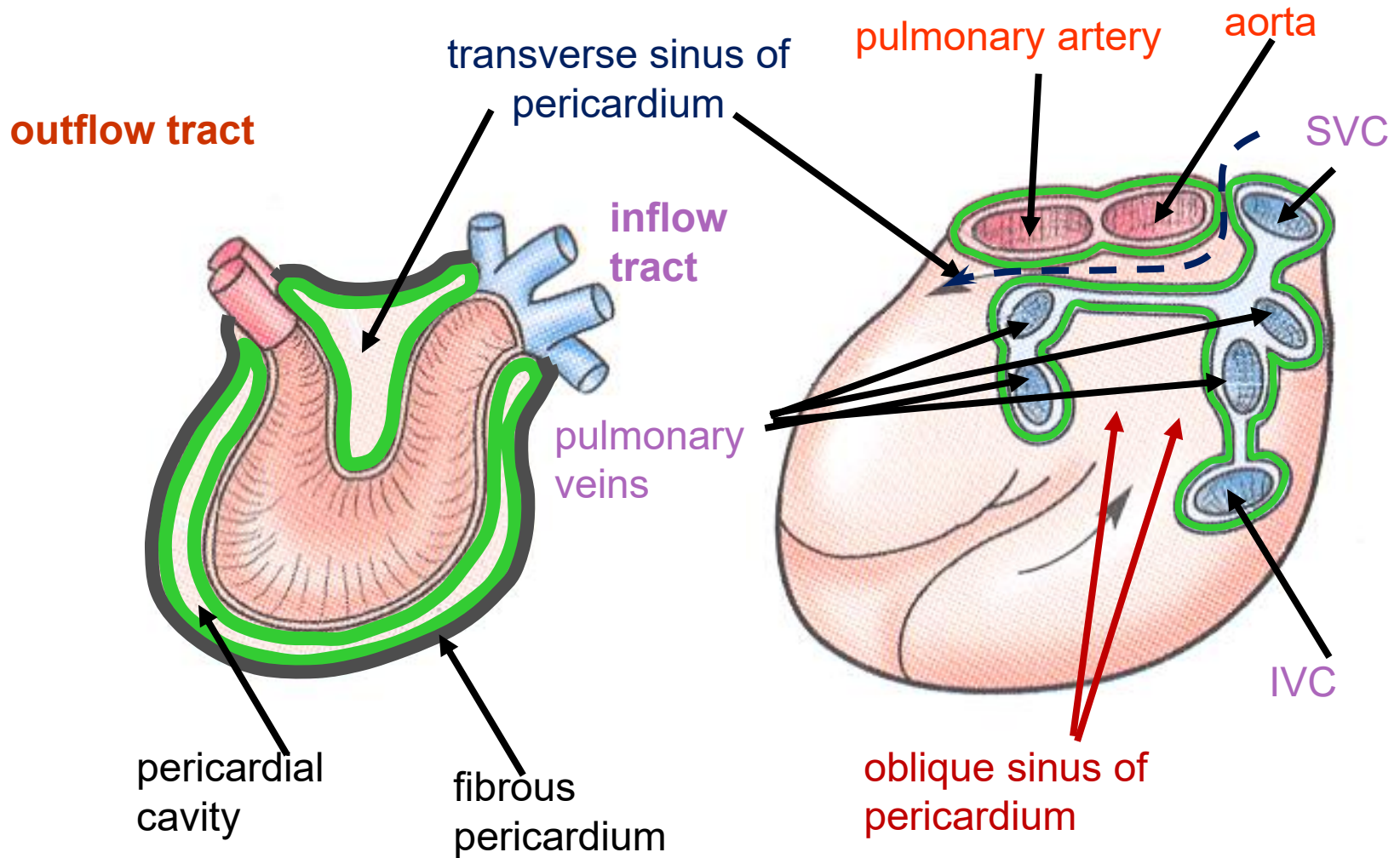

**Reflection Lines
(Vein - "Sappey" - "T")**

Pericardium



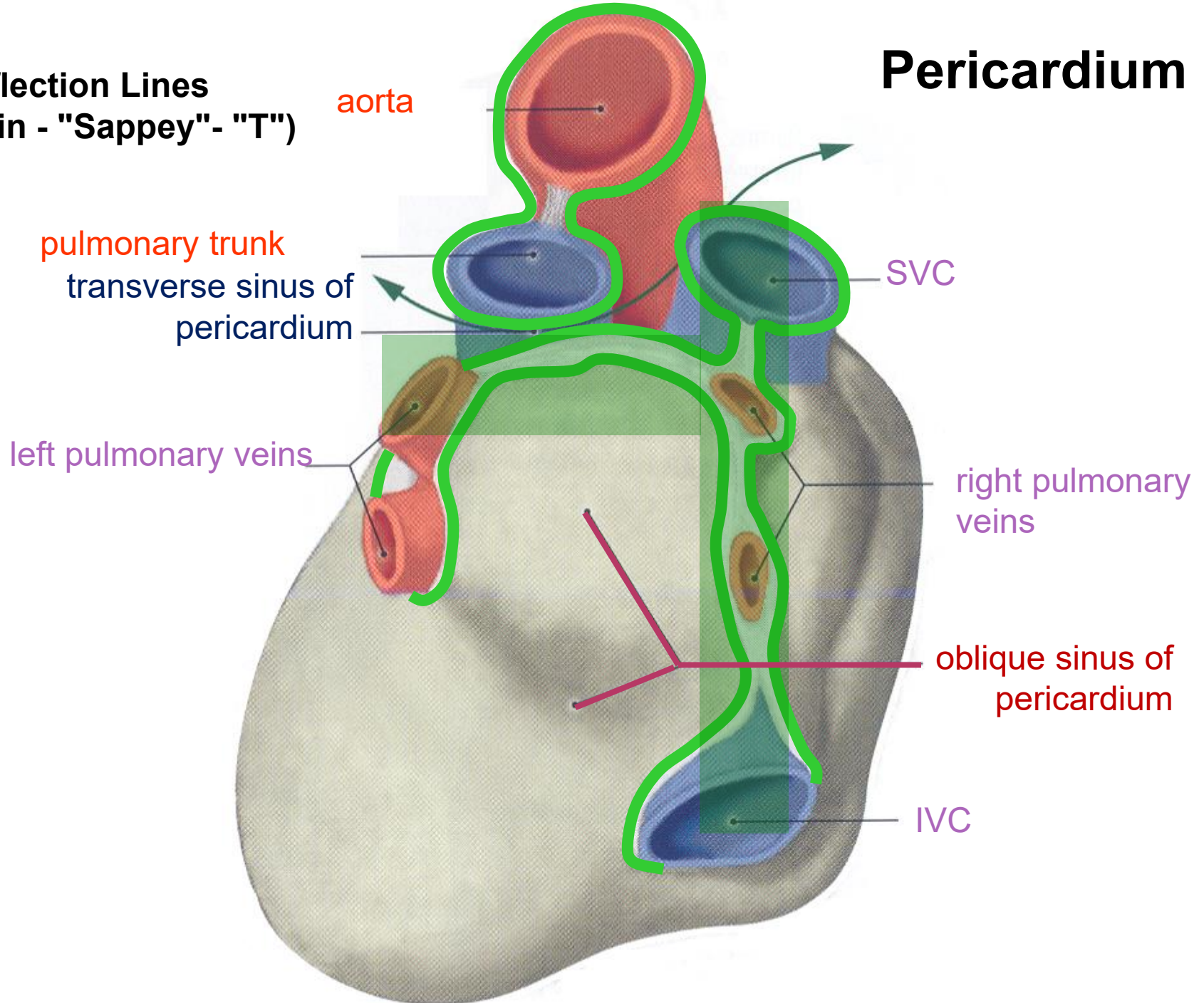

Pericardium

transverse sinus of
pericardium

oblique sinus of
pericardium



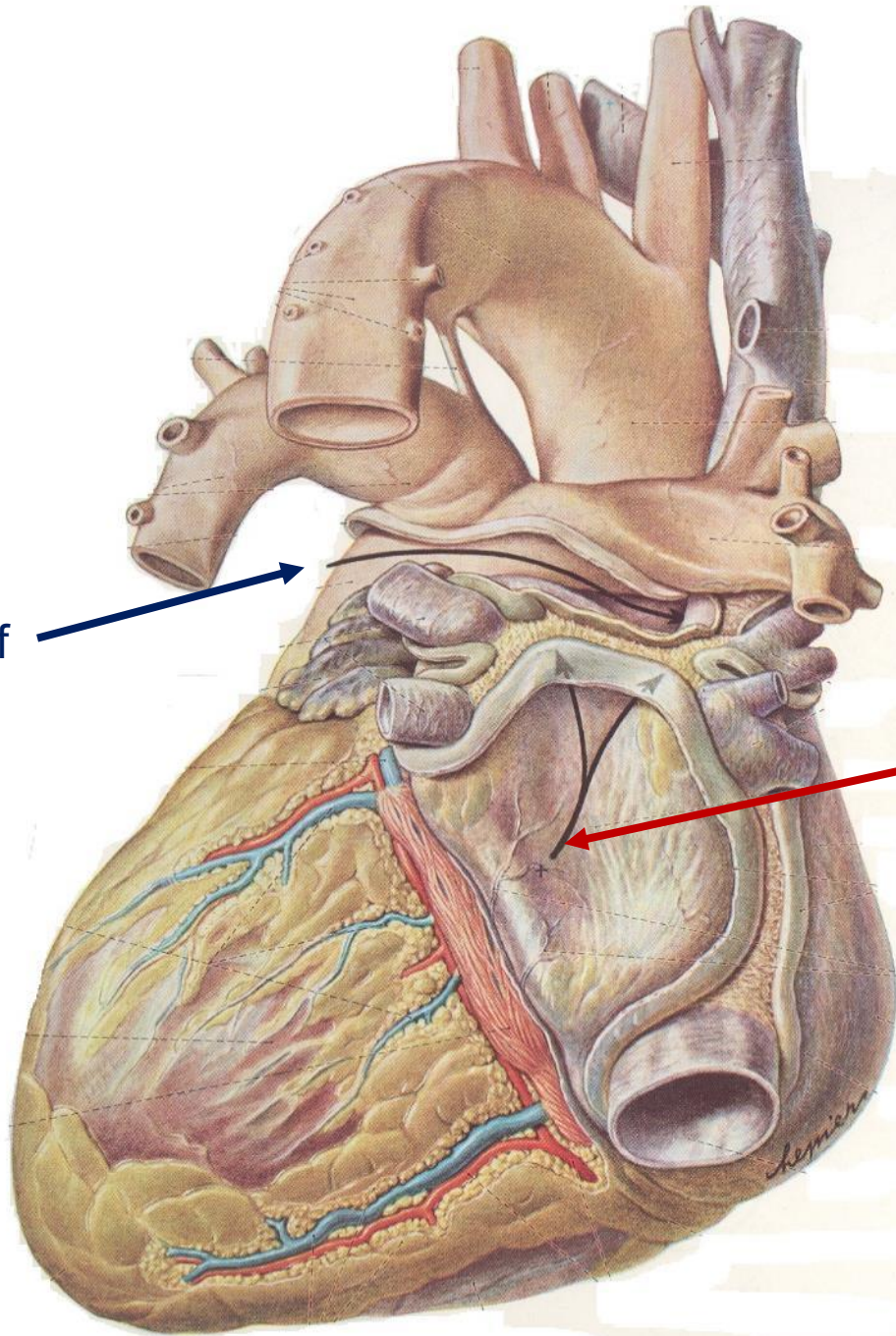

Reflection
Lines
(Vein -
"Sappey"- "T")

Pericardium

transverse
sinus of
pericardium

caval veins +
pulmonary
veins

aorta +
pulmonary
artery

oblique
sinus of
pericardium



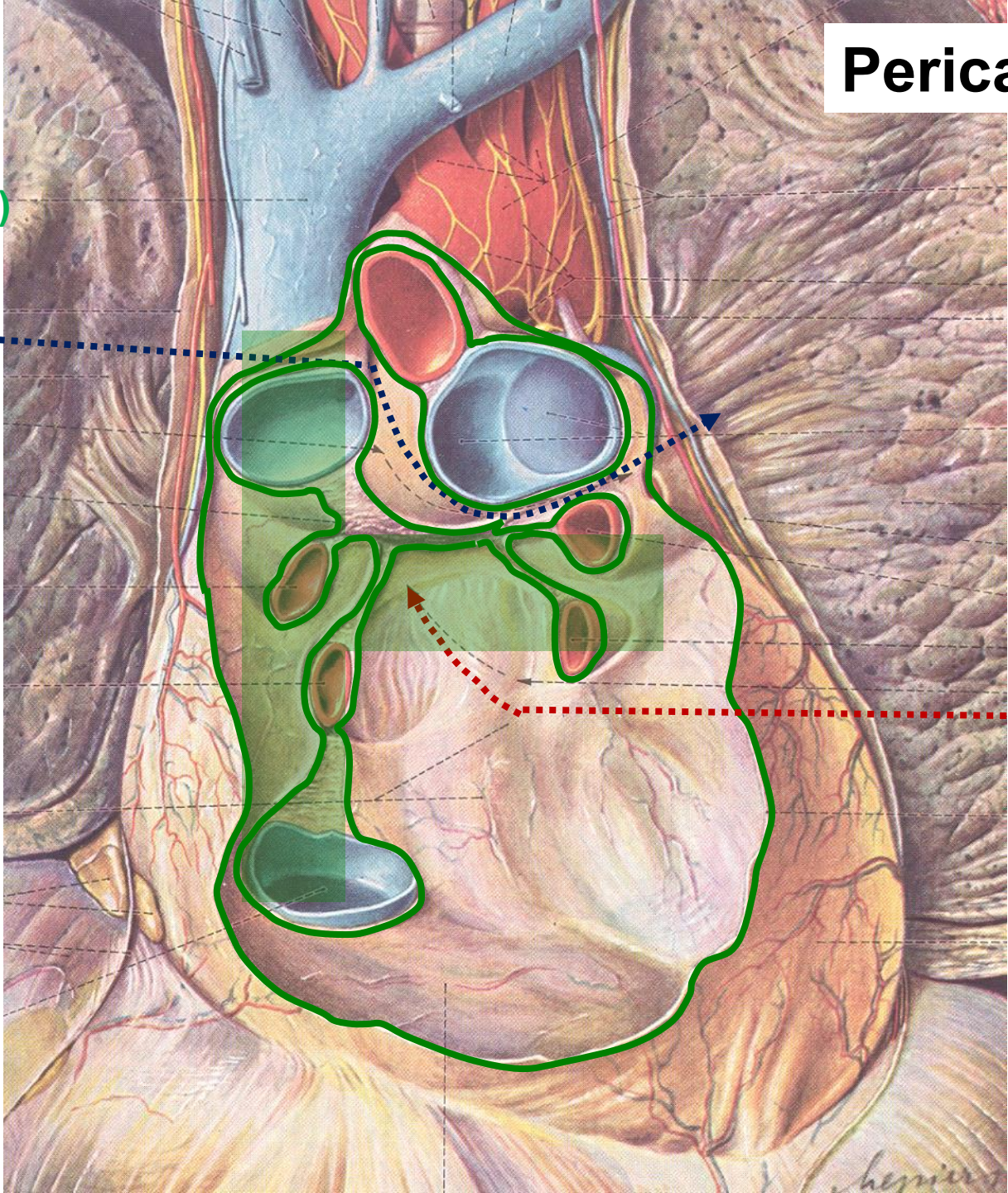

Pericardium



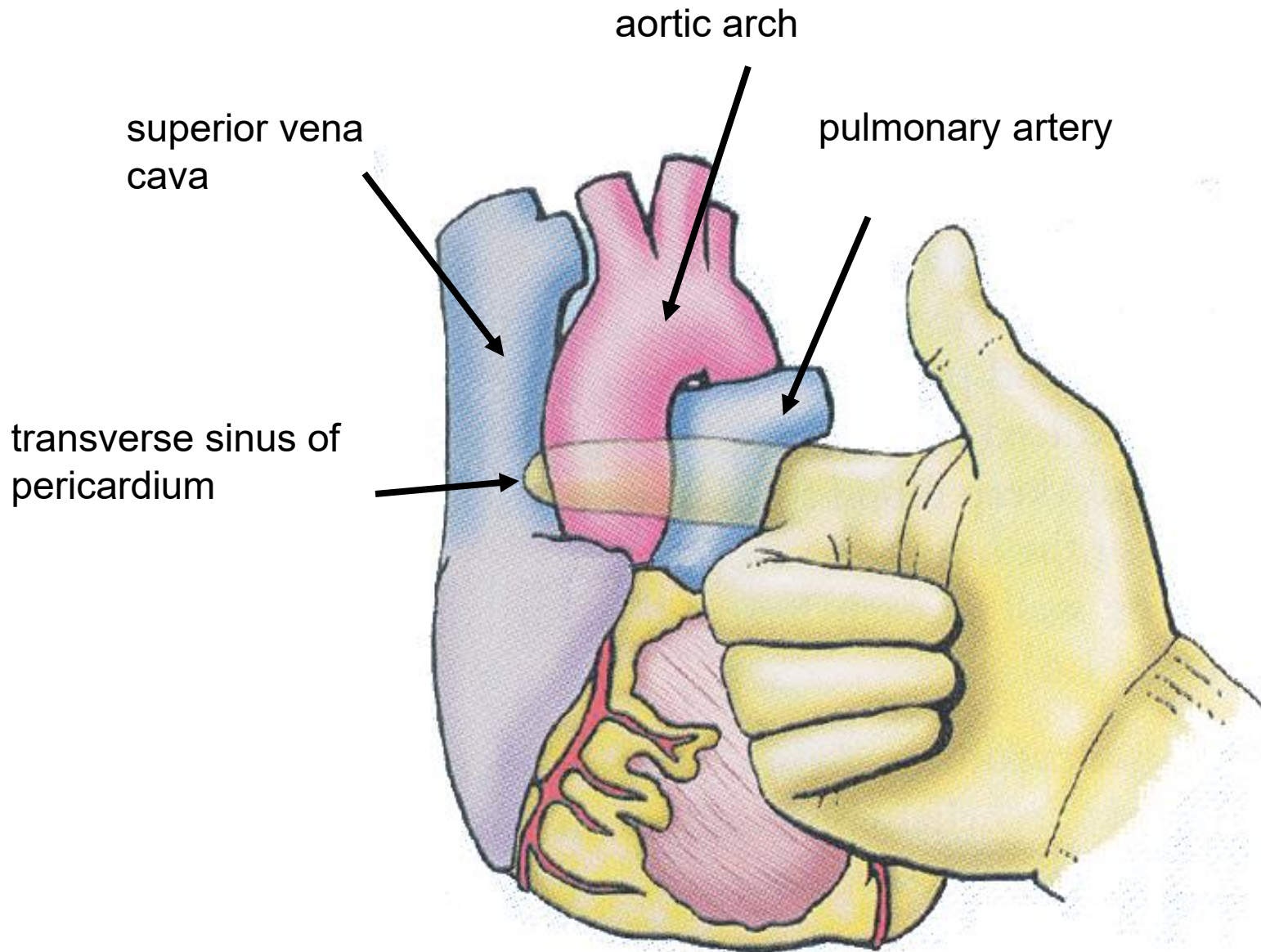

Pericardium



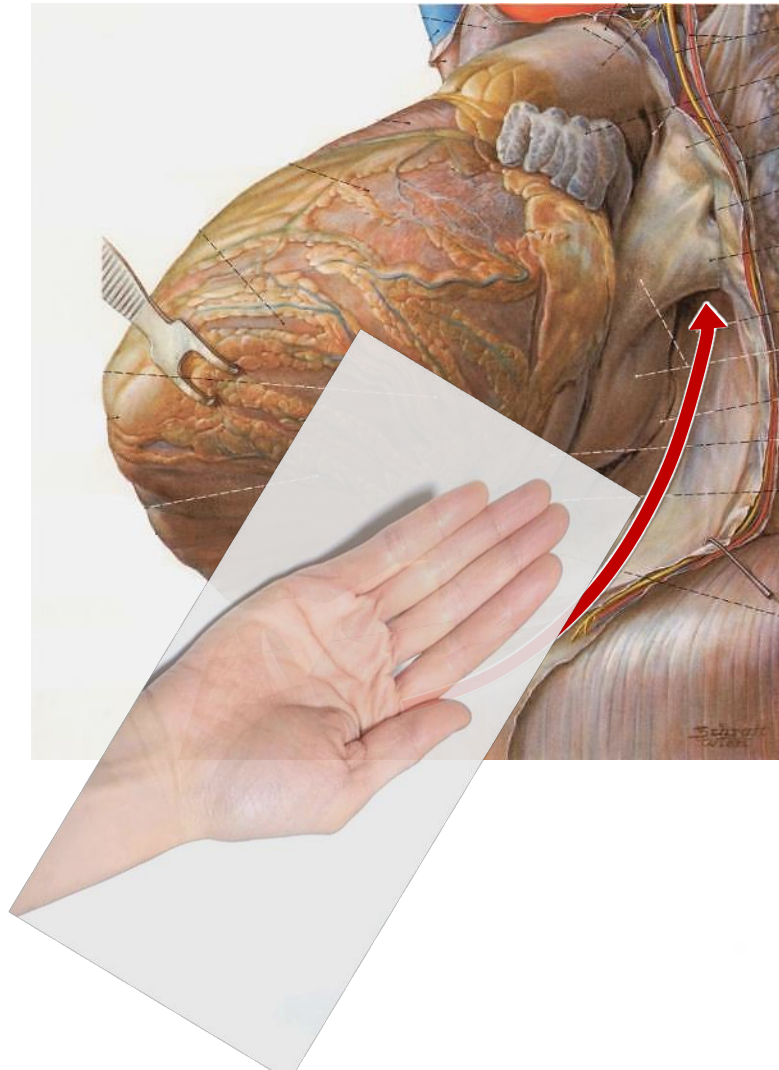

oblique sinus of pericardium



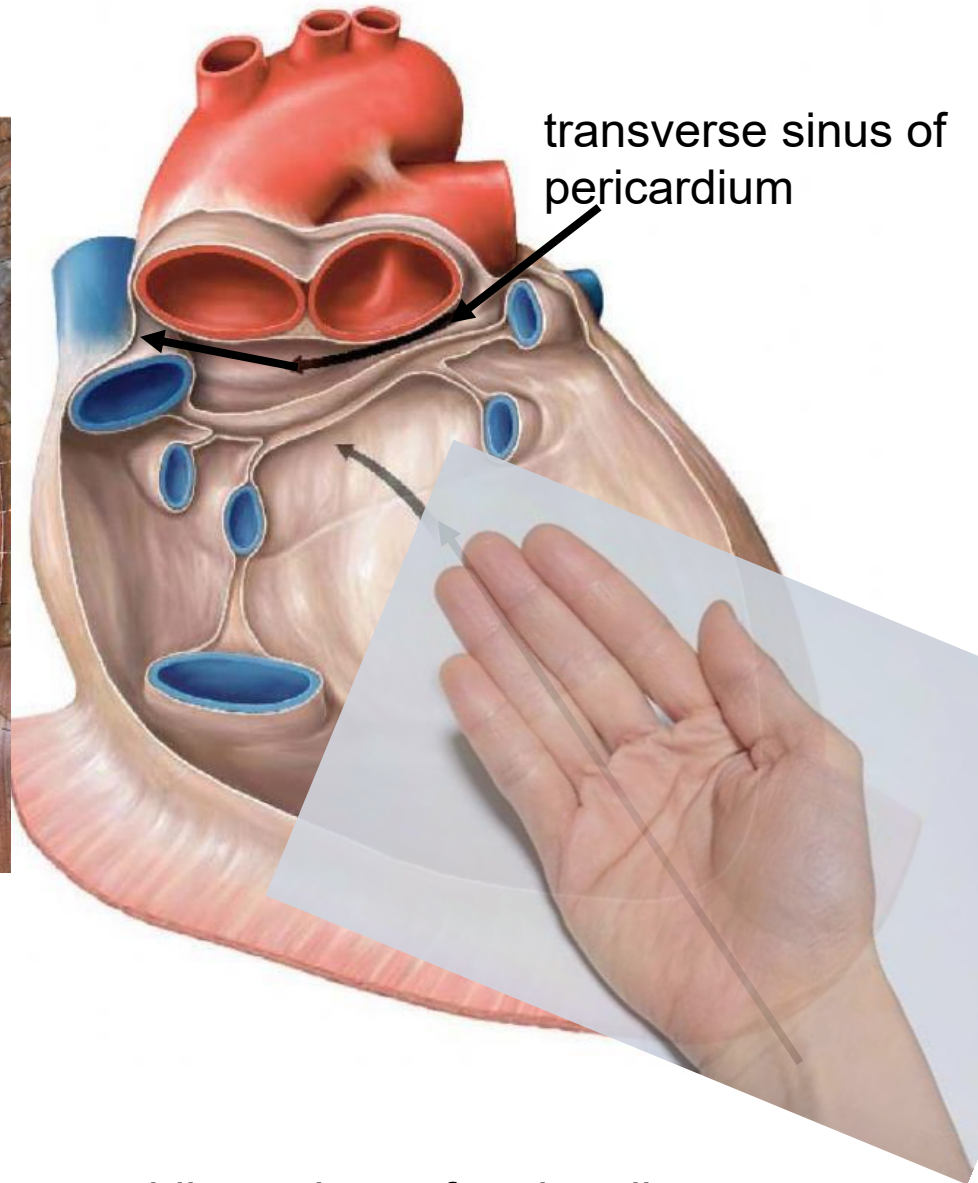

transverse sinus of pericardium

oblique sinus of pericardium